









Eccrine Spiradenoma

Circumscribed basophilic dermal nodule



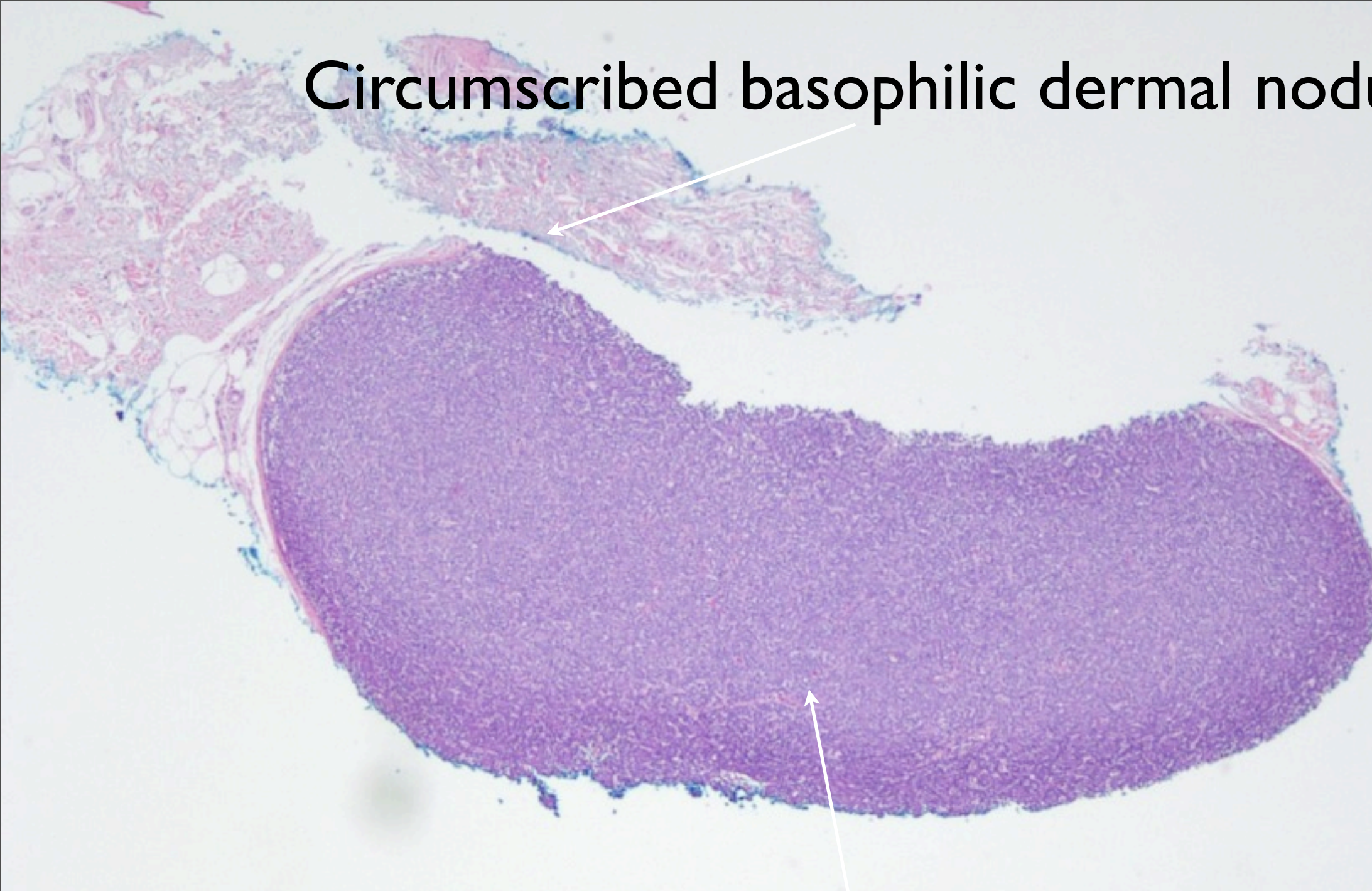

Small basophilic cells with mature lymphocytes